

On behalf of Vision Expo, we sincerely thank you for being with us this year.

Vision Expo Has Gone Green!

We have eliminated all paper session evaluation forms. Please be sure to complete your electronic session evaluations online when you login to request your Cletter for each course you attended! Your feedback is important to us as our Education Planning Committee considers content and speakers for future meetings to provide you with the best education possible.



+ Financial disclosures

- Shana Barrett Zeitlin, O.D. has no financial interests to disclose.
- All images were taken from the Internet. I do not own any of the images.



+ Goals

- List the skills necessary to perform the duties of an ophthalmic tech
- Discuss how the irreplaceable tech does his or her job Your input, please
- Examine case studies where tech input assisted in diagnosis and management

What does the doctor <u>really</u> want?

A mind reader

t

- Someone with 4 hands
- Ability to be in 2 places at one time
- Skin as thick as leather
- Always full of sunshine and happiness



+ The irreplaceable tech



These are tough times...

- In a volatile economy it pays to have job security
- If the doc feels you're irreplaceable, it's less likely that you'll be involved in downsizing
- You can command a higher salary if the doc is afraid of losing you
- The staff needs to be involved in maintaining patient base





— Andrew Carnegie ·

The only irreplaceable capital an organization possesses is the knowledge and ability of its people. The productivity of that capital depends on how effectively people share their competence with those who can use it.

AZ QUQTES

What the doc should expect

- The doc would love for all the techs to be of equal quality
 Knowledge, dependability, motivation, personality
- Self starter
- Anticipates well, troubleshoots systematically
- Takes ownership of matters
- Represents the practice even better than the doc
- Cares about the success of the practice



Exhavisted from watching me do

Everything

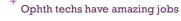

- Medical knowledge
 Ophthalmic examination
- Technical skills
- Practice management
- Coding and billing
- People skills
- Patients and coworkers



Medical knowledge

- A good listener, excellent history taking skills
- Understanding of diseases
- Anticipating appropriate diagnostic testing
- Triage handling urgencies and emergencies
- Pharmacology ophthalmic and systemic
- Broad knowledge of medical terminology ophthalmic and nonophthalmic

+

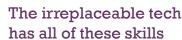

÷

Some ophthalmic medications by cap color

-		
Drug class	Cap color	Some possible drug names
Adrenergic agonist	Purple	Alphagan (brimonidine)*, apraclonidine
Adrenergic agonist combo	Light green	Simbrinza
Beta blocker	Yellow	Timoptic (timolol), -olol drugs
Beta blocker combo	Dark blue	Combigan (brim/tim), Cosopt (dorz/tim)
Carbonic anhydrase inhibitor	Orange	Azopt (brinzolamide), dorzolamide
Miotics	Dark green	Pilocarpine
Prostaglandin analogues	Teal	Xalatan (latanoprost), Travatan, Lumigan
Anti-infective	Tan, clear	-mycin (Azasite),-floxacin (Vigamox),Polytrim
Anti-inflammatory – NSAID	Gray	Prolensa, Ilevro, ketorolac, diclofenac
Anti-inflammatory-steroid	Pink, white	Prednisolone, loteprednol
Cycloplegic/Mydriatic	Red	Cycopentalate, homatropine, tropicamide
Anti-allergy*	White*	Pataday, Lastacaft

+ Medical knowledge

- Understanding of significance of ophthalmic signs and symptoms
- Knows causes of red eye
- Knows causes of sudden vision loss
- Understanding headache causes/management
- Understanding neuroimaging
- Understanding ptosis

t Ophthalmic examination

- Vision assessment
- Children, illiterate or non-English speaking adults, aphasia
- Refractions (retinoscopy)
- Pupil testing
- Motility testing Confrontation visual field testing
- Color tests
- Amsler Grid testing



Ophthalmic examination

- Tonometry
- Evaluating stereo vision, binocular vision
- Tear film assessment
- Tear break-up time, tear lake, RPS screening
- Tests for epiphora
- Dye disappearance test, Schirmer testing, basal tear secretion
- Diplopia assessment
- Special populations modifications
- Pediatric Geriatric
- Disabled/handicapped



+ Technical skills

- Visual field testing CVF, Humphrey, FDT, Goldmann
- Electrodiagnostic testing ERG, VEP
- Corneal pachymetry
- Contact lens fitting
 (soft, RGP, Ortho-K, scleral), troubleshooting, therapeutic
- Minor surgical assisting
- Low vision therapy

Technical skills

Autorefraction

+

- Advanced axial length measurements Corneal topography
- Anterior segment OCT
- Posterior segment OCT
- B-scan ultrasound
- IVFA preventing and responding to complications
- Fundus photography

Practice management

- Coding and billing
- Good chart documentation, EHR entry
- Scribing

÷

- Equipment maintenance
- Office maintenance infectious disease control
- Surgery scheduling
- Informed consent



- Practice management
- Handling biopsy or clinical specimens
- Obtaining lab results, reports
- Optical dispensing
- Maintaining contact lens inventory
- Cross-trained in front desk, clerical activity

+ People skills



- Provides warm environment for patients
- A good patient educator
- Surgical information regarding cataract, refractive, glaucoma surgery
- Post-op instructions
- Discussing newer treatments for AMD, DME (injections/implants)

People skills

- Good with patients no matter what
- Demonstrates empathy for patients
- Sensitive to patient needs, fears, concerns
- Managing the unhappy patient
- "Hand holding" the patient with difficult post-op course



+ People skills

- Excellent doctor : technician communication
- Demonstrates good teamwork
- Works at improving efficiency
- Arrives at work, ready to go, on time every day
- Being consistent, a non-complainer
- Sensitivity to personal doctor's needs, foibles





50 yo woman with redness OD for several weeks

- HPI No change in vision, no pain, discharge, tearing, photophobia. Recently fell while riding bike, hitting head on pavement. No LOC, headaches. Notes occasional "whooshing" sounds
- PMH negative
- ∎ Exam –

÷

- = VA 20/20 OU
- IOP 26 mmHg OD, 16 mmHg OS
 Slit Lamp corneas, AC normal; mild cataracts OU
- External exam:



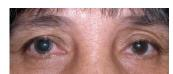



What do you observe?

+ Carotid cavernous fistula

- Communication between carotid artery and cavernous sinus (venous channel)
- Typically occur after trauma that creates a tear or hole in a branch artery of the internal carotid within the cavernous sinus
- High-flow artery!
- Retrograde blood flow from the cavernous sinus into the superior ophthalmic vein
- Dilation of the SOV and ophthalmic clinical manifestations

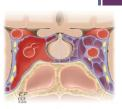

+ Carotid cavernous fistula

Vision loss, proptosis, lid swelling, diplopia, tinnitus

- Technician saw the pupil change, asymmetric IOP, dilated conjunctival vessels
 Alerted ophthalmologist immediately, who arranged immediate referral to neurosurgeon for
- surgical repair = Did not dilate the pupils which would affect diagnostic finding as well as constrict the blood vessels

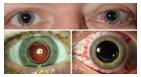

+ 37 yo man with redness, ♥ vision, photophobia, and eye pain

- HPI contact lens wearer, developed blurred vision with extreme pain (9/10) of OD about a week ago
- PMH negative
- ∎ Exam
- VA 20/60 OD, 20/20 OS
- Pupils normal
- Slit lamp see picture

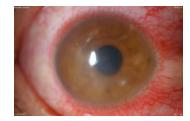

+

Technician noted pain seemed out of proportion to clinical findings. What question helped make the diagnosis?

Differential diagnoses?

28 yo woman with a history of HSV keratitis OD c/o worsening vision

- HPI initial presentation of HSV keratitis was 4 months ago, treated with topical trifluridine, oral valcyclovir. Acute infection resolved; vision remained moderately blurred. Pt presents complaining of progressively worsening blur.
- PMH none
- Meds none

÷

÷

- Exam
 VA 20/60 OD, 20/20 OS
 External mild injection
 Pupils normal
- Slit lamp:



- Technician asked the questions:
- Do you swim or use a hot tub? Do you wear your contacts while swimming?
- Knowing this history led to the doc obtaining the appropriate referral for testing for Acanthamoeba, rather than treating for bacterial keratitis Confocal microscopy, corneal biopsy are needed for diagnosis Treatment is with anti-protozoa agents – biguanides and diamidines
- Delay in treatment significantly worsens prognosis

+

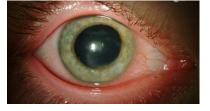

Because the technician knew the possible diagnosis she chose not to perform one routine portion of the exam. Which test?

t Neurotrophic keratitis

- Any condition affecting CNV can cause corneal anesthesia, resulting in neurotrophic keratitis H simplex, H zoster
 - Trigeminal neuralgia surgery
 - Acoustic neuroma
 - Topical anesthetics
- Diabetes mellitus, MS
- Contact lens wear, LASIK
- Chemical burns
- Treatment
- Tears, ointments, tarsorraphy, Mucomyst, tetracyclines
- Amniotic membranes, Oxervate

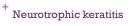

- In the setting of a red eye, check slit lamp exam for diffuse SPK prior to checking IOP (Goldmann tonometry)
- Because in this case the tech knew of the possible diagnosis, she anticipated the need to check corneal sensation
- Checked for fluorescein staining with fluorescein strip and NOT Fluress, which contains the anesthetic Benoxinate
- Using Fluress would have removed ability to check for corneal desensitivity

+ 35 yo female calls the office...

- Vision has been really foggy
- Night sweats have been really prominent
- Patient doesn't really want to come in because she thinks that she is coming down with the flu
- Nightsweats
- Flu-like symptoms
- Is this an ocular emergency or not?

+ What could night sweats indicate?

- ∎ Flu
- Infection
- Perimenopause
- Tuberculosis
- All of the above

+ What could foggy vision indicate?

- Inflammation
- Infection
- Change in refraction
- An emergency requiring immediate attention

+ Patient comes in to the office...

- Informs the tech that she recently had sinus surgery and had a major ear infection to her left ear
- Has noticed severe night sweats
- Family history of lupus

Pre-tests show...

+

- BVA 20/50 OD and 20/30 OS
- Very red, painful, irritated eyes
- EOM's and confrontation fields were within normal limits
- Pupils showed PERRL (-) APD

What additional tests should be done and what tests should be avoided?

+ Taking a closer look...

- Pinhole test
- Should always be administered when VA's are 20/30 or worse in one eye in an eye where refraction will not be performed
- IOP's
 - IOP's need to be checked...but... what about the red eyes?
 - Tonopen
 - I-Care tonometer
 - Goldmann

Pre-test Results

÷

- Pinhole showed no improvement
- Pressures were OD 8 mmHg and OS 9 mmHg
- What is the doctor's diagnosis?

+ Bilateral Anterior Uveitis

- Severe inflammation from uveitis can cause cloudy vision
- Other Signs and Symptoms:
- Redness Low IOP's
- Pain
- Light sensitivity

÷ How do we treat?

- Topical steroids
- Durezol or Pred Forte Topical cycloplegics
- Atropine, Homatropine
- Patient was Rx'd Durezol OU qid and asked to return to the office in 3 days for follow up
- Bloodwork ordered to rule out systemic cause of uveitis

+ Cloudy Vision

- Cloudy Vision can be a sign of:
- Elevated IOP's Acute Angle Closure
- Uveitis
- Keratitis
- Cataracts

÷

- PCO Retinal Changes
- The list goes on and on...

- ÷ 43 yo woman presents with gradual vision loss OD after head injury
 - HPI patient was struck on head by heavy box while at work. Developed headache, severe vision loss afterward
 - PMH mild hypertension, chronic fibromyalgia
 - ∎ Exam
 - VA Counting fingers OD, 20/20 OS
 Pupils equal, reactive, -APD

 - EOM full, with pain on eye movement
 Refraction +0.25-0.50x090 OU (autorefraction)
 - Slit lamp exam normal
 - Visual Fields -



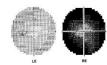

- The technician noted that the patient needed much more time for the test OD, with multiple stops to refixate
- Suspicious that the test was so difficult OD, she repeated the test with BOTH EYES OPEN, telling the patient the first part of the test was for the right eye and the second part for the left



Functional visual loss

- A decrease in visual acuity or loss of visual field without underlying organic or physiologic basis
- Malingering often in patients seeking disability or monetary gain
 Caution with children (acuity, glasses)
- Hysterical/psychological
- Also called "nonorganic visual loss" (NOVL)
- A diagnosis of exclusion
- Very time consuming and costly
- In this case, the technician monitoring the performance of the VF test detected inconsistency, pointing toward the diagnosis

+ Tests for functional visual loss

When the complaint is binocular vision loss When the

- Navigation
- Fingertip touching
- Mirror test
- OKN drum
- Shock test

APD

- Fogging
- Titmus stereo test
- Duochrome test
- Base out prism test

⁺ 72 yo man 3 weeks s/p cataract extraction OS

- Uncorrected postop acuity of 20/100 that corrects with -2.75-0.50x90 to 20/20
- Pre-op visual acuity 20/50, no improvement with refraction
- No significant past ocular history
- PMH significant for hypertension, enlarged prostate
- Uncomplicated cataract extraction with lens implantation
- Patient asks the technician what went wrong is it possible I got the wrong implant? What do you answer?

+ Technician – patient communication issues



- Always tell patient to discuss the issue with the doctor no matter how much they press you
 Patients will look for contradictions in information as fuel for litigation
- The patient is told that the best option is to exchange the intraocular lens. Once the doctor leaves and you go to schedule to exchange, the patient asks you, "If you were in my situation, what would you do?
- How do you respond?

+ Technician – patient communication issues

- Always tell the patient that everyone's circumstances are different
 The factors that an individual uses to make a decision are based on each person's medical status, family history, visual demands
- Be empathic, but clear

69 yo woman with complaint of chronic tearing

- \blacksquare HPI several month history of excessive tearing OS greater than OD
- PMH HTN, GERD, anxiety, hyperthyroid, seasonal allergies
- Meds HCTZ, Xanax, Propylthiouracyl, Claritin
- Examination
- VA 20/25 OU
- External exam normal Pupils – normal
- Slit Lamp cornea clear, tear lake overflowing

Epiphora (excessive tearing) work-up

- What is tearing a result of?
- Overproduction
- Dry eye syndrome including blepharitis Lid malposition – trichiasis, entropion/ectropion, lagophthalmos
- Corneal disease
- Conjunctival disease- chalasis Allergy

÷

- Under-drainage Punctal stenosis
- Nasolacrimal duct obstruction

Epiphora workup

- Tests for tear overproduction
- Shirmer Phenol red
- Tests for under-drainage
- Dye disappearance Lacrimal probing
- Lacrimal irrigation
- Jones

⁺ 55 yo female with blurred vision

- Returns to office with complaints of blurred vision through her glasses "Things are just blurry. Nothing is clear"
- VA with glasses is 20/25 with difficulty Best corrected VA's OD 20/20 OS 20/20 Refraction shows no change
- Near VA's are 20/20 OU
- Optician has confirmed that all measurements are correct and the frame is adjusted properly

t Blurry Vision....hmmm

- Dry eye syndrome
- Mild cataracts
- Diabetic vision fluctuations
- Prescription error
- Dirty eyeglass lenses
- I hate my frame choice OR MY HUSBAND HATES MY FRAME CHOICE









- Because the tech was aware of the different causes of epiphora, he prepared the patient for tests for both overproduction and underdrainage
- The appropriate testing materials were in place when the physician arrived, resulting in a "Wow!" response

Identifying the root of the complaint

- Do you like the frame style?
- Have you gotten compliments on your frame?
- Does the frame feel good when you have it on your face?
- Is there anything that you would change about the frame?

÷ 32 yo man with complaints of progressive blurring of vision

- HPI patient reports a history of progressive blurring of vision over the past several months. No complaint of pain, redness, photophobia, flashes or floaters. He also notes a history of requiring new glasses Rx 4 times in the past 5 years.
- PMH Asthma, seasonal allergies, eczema of hands, elbows
- Meds antihistamines, nasal steroids
- Examination
 = VA = 20/50 OD, 20/40 OS: no improvement with refraction (high cylinder)
 = External exam quiet
 = Pupils normal
 = Conj quiet
 = Sili Lamp normal

÷

In the setting of painless blurring of vision in a young patient where refraction does not improve the vision, what test would you perform next?

Keratometry, Corneal Topography

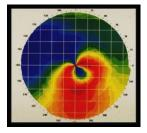

+ Keratoconus

- Degenerative disorder causing
- thinning of the cornea High astigmatism, severe distortion of vision
- Younger to middle aged
- RGP's, scleral lenses, intrastromal rings, cross-linking, riboflavin, corneal transplant

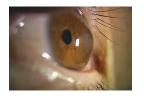

⁺ 47 yo woman with itchy eyes, blurry vision

- HPI one week history of itching, blurred VA, mild redness. No known cause
- Past ophth hx Optic neuritis due to MS since 2005, LASIK, dry eye syndrome
- PMH MS, HTN, hypothyroidism
- Meds levothyroxine, baclofen, simvastatin, lisinopril, Refresh
- Allergies NKDA

÷

Examination

- VA 20/20 OU
- Pupils normal, no APD
- IOP 12 mmHg OU
- Lids erythematous, thickened, scaly skin OU
- Conj erythema
- Cornea LASIK flap OU, diffuse SPK
- AC quiet

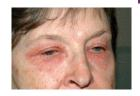

+ Differential diagnosis

- Allergic contact dermatitis
- Seborrheic dermatitis chronic, recurrent
- Contact urticaria within 30 minutes of contact, patients with significant allergy history
- Rosacea
- Psoriasis
- Food allergy/sensitivity

What was the source of the skin change in this patient?

- Because the tech knew this was likely an allergic contact dermatitis, she questioned the patient about potential allergens
- New soaps, shampoos
- New cosmetics,
- New detergentsNew ophthalmic meds

÷

- Sunscreens





+ Conclusion

- The quality of your work can impact the doctor's ability to make a correct diagnosis
- You make a difference
- Read, ask questions, seek knowledge, be aware of new technology
- Grow an extra hand or two and work on cloning yourself



Thank you! dr.barrettzeitlin@gmail.com